# Shilpa Scans

ULTRASOUND CENTRE



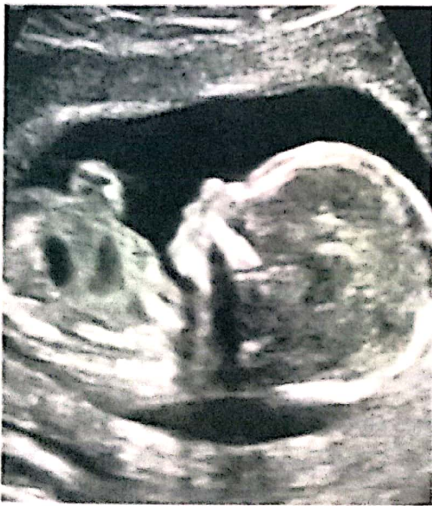

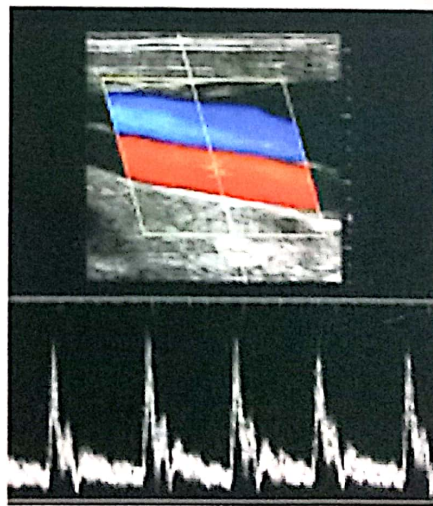

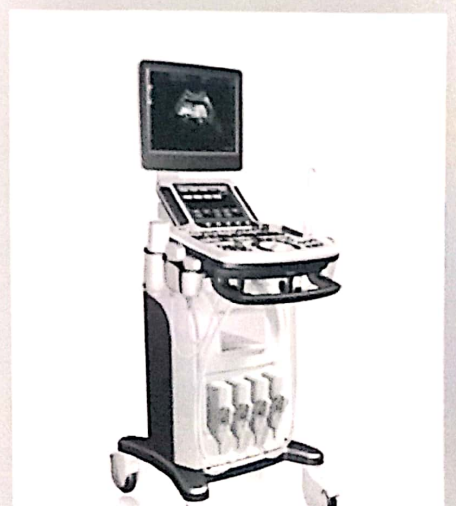

3D/4D ULTRASOUND | COLOUR DOPPLER | FETAL ULTRASOUND

**For Appointment : 9884843835 Email : [shilpascanss@gmail.com](mailto:shilpascanss@gmail.com)**  
**No. 5/91, Church Road, Perungudi, Chennai - 600 096.**



Scanned with OKEN Scanner



# Shilpa Scans

ULTRASOUND CENTRE

Committed to diagnostic accuracy

|                  |                                   |               |            |      |                       |
|------------------|-----------------------------------|---------------|------------|------|-----------------------|
| NAME             | MR. MUNNA KUMAR                   | ID NUMBER     | SS3861     | DATE | 15.02.2025<br>07.00PM |
| AGE/ GENDER      | 33/M                              | REF PHYSICIAN | DR. RUBIKA |      |                       |
| CLINICAL HISTORY | Right renal calculus on follow up |               |            |      |                       |

## USG KUB

### Kidneys:

RT.Kidney measures 9.5 x 4.6 cms, normal in size, site and echotexture.

Cortico medullary differentiation is maintained.

Pelvicalyceal system is normal.

Thin walled cysts measuring 12 x 15 mm and 18 x 17 mm is noted in the upper pole with thin internal septation in the former. Calculus measuring ~4.5 mm is noted in upper pole.

LT.Kidney measures 11.0 x 5.7 cms, normal in size, site and echotexture.

Cortico medullary differentiation is maintained.

No calculus noted. Pelvicalyceal system is normal.

### RIF:

Appears normal.

No free fluid is seen in abdomen.

### Urinary Bladder:

Is well distended and normal. No abnormal wall thickening. No intraluminal echoes/ calculus.

### Prostate:

Normal in size and measures 3.1 x 2.6 x 2.9 cms (Volume - 12.7 cc).

Seminal vesicles are normal.

No free fluid in abdomen.

No evidence of any significant lymphadenopathy seen.

### Impression:

- Right renal cortical cysts as described
- Right renal calculus

Dr. Shilpa Vijayasekar MDRD, DNB, EDiR, DICRI  
Consultant Radiologist.